



■ BY DEBRA LYNCH, DIRECTOR OF NURSING

BEFORE USING DERMASAVER ??????????



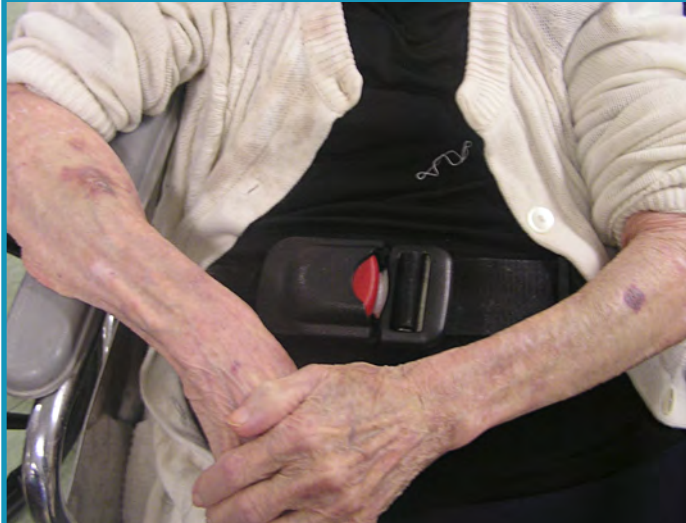

12/25/07

??????????

The resident is a 91 year old female with multiple bruises and skin tears to bilateral forearms. The resident has a diagnosis of ambulatory dysfunction, depression, dementia, Alzheimer's disease and fractured pelvis. There are multiple behavioral and safety awareness issues resulting in bruising and skin tears.

On December 25, 2007, DermaSaver Skin Tubes were initiated bilaterally. Areas improved slowly as the skin tube provided protection from injury due to behavioral and safety awareness issues. Geri sleeves had been utilized prior to the DermaSaver Skin tubes but without significant improvement or protection from injury.

??????????



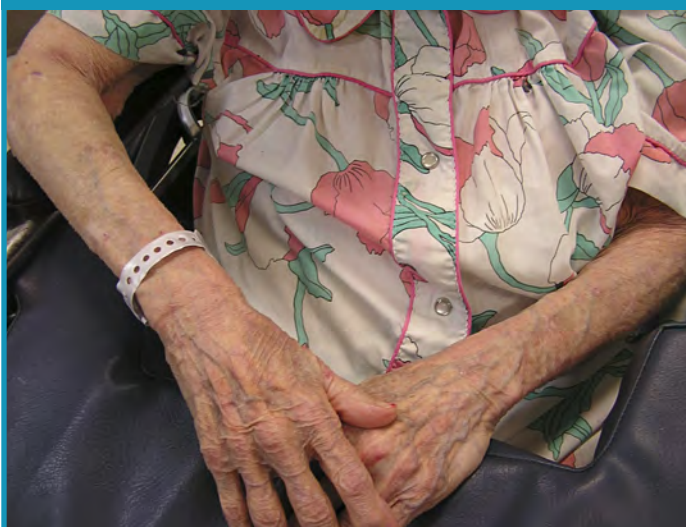

3/4/08

??????????

DERMASAVER ??????